Original article



Clinical Profile and Management of Peritonsillar Abscess in a Sub Saharan Africa

Waheed Atilade Adegbiji¹, Gabriel Toye Olajide^{*2}, Aluko AbdulAkeem Adebayo³

¹ENT Department, Ekiti State University Teaching Hospital, Ado Ekiti ,Nigeria; awagbiji@ yahoo.com ²ENT Department, Federal Teaching Hospital Ido-Ekiti, Nigeria/Afe-Babalola University College of Medicine and Health Sciences, Ado-Ekiti/Nigeria; toyeolajide@ yahoo.co.uk

³ENT Department, Aminu Kano Teaching Hospital, Kano, Nigeria; abdulakeemaluko@ gmail.com

Corresponding Author: Dr Gabriel Toye Olajide; toyeolajide@ yahoo.co.uk

Received 08 December 2019;

Accepted 27 December 2019;

Published 09 January 2020

Abstract

Background: Peritonsillar abscess is a common pathology that presents to an otolaryngologist with poor documentation especially in developing countries.

The aim of this study was to describe the clinical profile and management of peritonsillar abscess in our practice.

<u>Material and Method</u>: This was a retrospective study of patients presenting to our Ear, Nose and Throat facility with diagnosis of peritonsillar abscess. Information obtained includes detailed demographic characteristics, clinical findings and management of the patients. All obtained data were collated, entered into computer system and analyzed using SPSS version 18.0.

<u>Results:</u> Prevalence of peritonsillar abscess was 0.2%. There were 38.9% males and male to female ratio was 1:1.6. Duration of illness at presentation with more than 1 week was 75.9% and single episode occurred in 85.2%. Right peritonsillar abscess accounted for 66.7% and aspirated pus of more than 5 ml was recorded in 48.1%. Majority (87.0%) of the patients was referred and 42.6% of such referral is by family physician. Patients seen in ear, nose and throat outpatient clinic were 83.3%.

Common symptoms at presentation were fever, sore throat, odynophagia and otalgia in 100%, 94.4%, 90.7% and 59.3% respectively. All the patients (100%) had enlarged tonsils and with deviated uvula on clinical examination followed by 98.1% exudate on the tonsils and 31.5% trismus. Test aspirate confirmed peritonsillar abscess in 68.5% and all revealed growth of bacteria. Common isolated bacteria were 35.2% Streptococcus species and 11.1% Staphyloccocus aureus.

Isolated Streptococcus species and Staphylococcus aureus had 100% sensitivity to cefuroxime, gentamicin, azithromycin, ceftazidine, Amoxicillin and Streptomycin.

Prior prehospital treatment was received by 81.5% patients. Hospital treatments were surgical intervention and medical treatment in 90.7% and 100% respectively. Recurrences occurred in 3.7% during followed up.

Conclusion: Peritonsillar abscess are common disorder with female preponderance in this study. The prevalence recorded in this study was 0.2%. It usually mimic other causes of fever hence eye index of suspicion is essential. Surgical treatment remains the effective mode of management in our study.

Keywords: Profile, Peritonsillar abscess, Bacteriology, Management, Nigeria

Introduction

Peritonsillar abscess are acute infection of peritonsillar space secondary to mainly acute tonsillitis. Peritonsillar abscess is associated with collections of purulent material in peritonsillar space behind the tonsil and in front of superior constrictor and palatopharyngeus muscle.^[1,2] Usually there is a transition phase of the peritonsillar inflammatory process becoming an abscess or quinsy. No suppuration or collection in per tonsillitis. Both are however the most common complication of poorly or untreated acute tonsilitis.^[3,4]

It is one of the most commonly occurring acute suppurative infections of the head and neck potential space in children and young adults worldwide. Peak incidence occurred in children in the second decade while in adults 20 to 40 years of age.^[5,6]

This always first presented to the family physician and as emergency in the casualty department of the hospital. Appropriate skills and experience is required by untrained hand for diagnosis. Classical presentations are sore throat, odynophagia, neck pain, fever, malaise, otalgia and dysphagia. There is associated characteristic trismus accompanied with hot potato speech.^[9,10] Clinical examination of the oropharynx reveal marked asymmetry of the both tonsillar enlargement with erythema and oedematous peritonsillar area with displacement of the uvula to the contralateral side.^[7]

Prompt recognition and initiation of therapy is important to avoid potential serious complications. Peritonsillar abscess is one of the head and neck infections in adults. The onset of peritonsillar abscess usually starts from superficial infections and progressively developing into tonsillar cellulitis. Peritonsillar abscess complications that may occur include expansion into parapharyngeal infection, mediastinitis, dehydration, pneumonia, intracranial infections such as cavernous sinus thrombosis, meningitis, brain abscess and airway obstruction.^[8]

Peritonsillitis and subsequently peritonsillar abscess arises from complicated untreated or poorly treated acute tonsillitis. If they were mismanaged it leads to further untoward effects. An untreated or improperly treated case may leads to parapharyngeal space abscess, retropharyngeal abscess, sepsis, airway obstruction or death in severe cases.^[11]

There is no data on patients with peritonsillar abscesses in south western Nigeria and has not been vastly discussed in the literature compare to developed countries.^[12,13] The aim of this study was to describe the clinical profile and management of peritonsillar abscess in south western Nigeria.

Materials and Methods

This was retrospective study carried out on all patients treated on account of peritonsillar abscess. The study was carried out by using the clinic and medical records of patients who came to Ear, Nose and Throat Department of Ekiti state university teaching hospital, Ado Ekiti, Nigeria. All the patients with peritonsillar abscess over a period of ten years, between January 2009 and December 2018 were studied. The teaching hospital apart from rendering a primary and secondary health care services, also serves as a referral center to surrounding states of Ondo, Kwara, Osun and Kogi. Records of all the patients (54) diagnosed as having peritonsillar abscess that were seen and treated in the Accident and Emergency unit, ENT clinic and wards was retrieved from the hospital medical record department. Information retrieved include their socio-demographic characteristics, presenting complaints, pre hospital treatment, past medical and surgical history were recorded. Detailed clinical findings on general examination, oropharyngeal, other otorhinolarygologic, head and neck were extracted and documented. Results of the test aspirate that was sent for microscopic, culture and sensitivity were also retrieved from the patient's case notes and recorded. Patients with incomplete medical records were excluded from this study. All obtained data were collated, entered into computer system and analyzed by SPSS version 18.0. The data were further tabulated and presented descriptively in frequency tables and charts. Permission for this study was obtained from the hospital Ethical and research committee.

Results

A total number of 17,681 patients were seen in ear, nose and throat department over the studied period out of which 54 patients had a diagnosis of peritonsillar abscess. Based on aspiration test, 37 (68.5%) were confirmed to have peritonsillar abscess while 17 (31.5%) showed evidence of peritonsillitis, given a prevalence of 0.2%.

The age group 21 - 30 years has the highest number of patients (46.3%) and the least (1.9%) was recorded at age group of \geq 41 years. Figure 1

There were 21 (38.9%) males and 33 (61.1%) females. Male to female ratio was 1:1.6. Urban dwellers in 29 (53.7%) were commoner than rural dwellers in 25 (46.3%). Those that practice Christianity accounted for 48 (88.9%) while Muslim faith accounted for 6 (11.1%). Educational levels of the patients were 18 (33.3%) post-secondary, 17 (31.5%) primary and 13 (24.1%) secondary. Patient's occupations were mainly 15 (27.8%) business, 14 (25.9%) artisan and 11 (20.4%) students/apprentice. As demonstrated in table 1.

Large percentage of patient, 41 (75.9%) presented after one week while 13 (24.1%) presented in one week or less. Single episode of peritonsillar abscess occurred in 46 (85.2%) while recurrence occurred in 8 (14.8%). Right peritonsillar abscess accounted for 36 (66.7%) while left peritonsillar abscess accounted for 18 (33.3%). Aspirated pus of less than 5 ml was recorded in 11 (20.4%) while more than 5 ml was recorded in 26 (48.1%). As showed in table 2.

Majority 47 (87.0%) of the patients were referred while self-reporting was 7 (13.0%). Major sources of referral was by family physician in 23 (42.6%) of patients. This was followed by 14 (25.9%) paediatrician and 10 (18.5%) casualty officer. As illustrated in figure 2.

Emergency presentation was less common in this study. There were 45 (83.3%) patients seen in ear, nose and throat outpatient clinic while 9 (16.7%) were seen at the emergency ward. Common symptoms at presentation were fever, sore throat, odynophagia and otalgia in 54 (100%), 51 (94.4%), 49 (90.7%) and 32 (59.3%) respectively. Frequent signs on clinical examination were 54 (100%) enlarged tonsils, 54 (100%) deviated uvula, 53 (98.1%) exudate on the tonsils and 17 (31.5%) trismus. As shown in table 3.

Aspirate was sent for microscopy, culture and sensitivity in those that have peritonsillar abscess. No bacteria were isolated from 8 (14.8%) aspirate. Common isolated bacteria were 19 (35.2%) Streptococcus species, 6 (11.1%) Staphyloccocus aureus, 3(5.6%) Klebsiella species and H. Influenza 1(1.8%). This is demonstrated in figure 3.

Isolated Streptococcus species and Staphylococcus aureus from the aspirates were 100% sensitivity to cefuroxime, gentamicin, azithromycin, ceftazidine, Amoxicillin and Streptomycin while Staphylococcus aureus further had 100% sensitivity to Ampicillin and Cephalexin. Both showed some sensitivity to Floxapen and co-trimoxazole. As illustrated in table 4.

Prior treatment was received by 44 (81.5%) patients and these treatments were received through herbal in 22 (40.7%) patients, 19 (35.2%) over the counter and 13 (24.1%) pharmacy. Hospital treatments were surgical intervention and medical treatment in 49 (90.7%) and 54 (100%) respectively. Surgical treatments were 49 (90.7%) needle aspiration, 32 (59.3%) incision and drainage and 13 (24.1%) tonsillectomy. Medical treatment were antibiotics, analgesic and gargle in all patients. Recurrence occurred in 2 (3.7%) during followed up. The recurrences occurred in multiple episode patients and were noticed after 3 months of follow up.

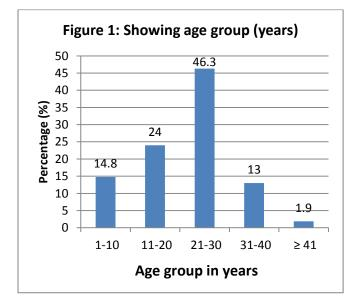

Table 1: Sociodemographic features of the patients

Sociodemographic features	Number	Percentage (%)
Sex		
Male	21	38.9
Female	33	61.1
Dwelling		
Urban	29	53.7
Rural	25	46.3
Religion		
Christian	48	88.9
Muslim	6	11.1
Education level		
Nil formal	6	11.1
Primary	17	31.5
Secondary	13	24.1
Post-secondary	18	33.3
Parent/patient Occupation		
Students/apprentice	11	20.4
Business	15	27.8
Artisan	14	25.9
Civil servant	9	16.7
Farming	6	11.1

Table 2: Characteristics of peritonsillar abscess among patients

Characteristics	Number	Percentage (%)	
Duration prior to			
presentation	13	24.1	
< 1week	41	75.9	
>1week			
Recurrency	46	85.2	
1 episode	8	14.8	
Recurrent			
Laterality	36	66.7	
Right	18	33.3	
Left			
Volume of pus	17	31.5	
Nil	11	20.4	
< 5ml	26	48.1	
> 5ml			

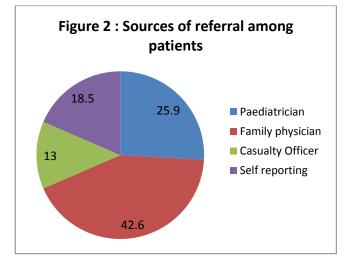

Table 3: Clinical features among patients

Clinical features	Number	Percentage	
		(%)	
Sore throat	51	94.4	
Otalgia	32	59.3	
Neck pain/cervical lymphadenopathy	16	29.6	
Trismus	17	31.5	
Odynophagia	49	90.7	
Enlarged tonsils	54	100	
Deviated uvula	54	100	
Fever	54	100	
Exudate	53	98.1	

NB: Some patient presented with more than one clinical features

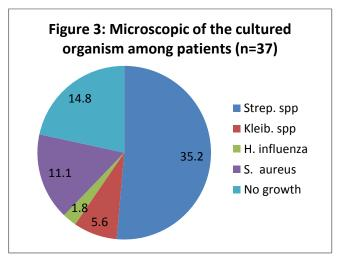

Table 4: Antibiotic sensitivity among the patients

	Strept.	Staphyl.	Klebsiella	Haemop
Sensitivity	species	aureus	species	hilus
	n (%)	n (%)	n (%)	influenza
				n (%)
Cefuroxime	19(100)	6(100)	3(100)	1(100)
Gentamicin	19(100)	6(100)	2(66.7)	1(100)
Azithromycin	19(100)	6(100)	3(100)	1(100)
Ceftazidine	19(100)	6(100)	3(75.0)	1(100)
Amoxicillin	19(100)	6(100)	2(66.7)	1(100)
Streptomycin	19(100)	6(100)	2(66.7)	0(0)
Ampicillin	14(73.7)	6(100)	2(66.7)	0(0)
Cephalexin1	14(73.7)	6(100)	2(66.7)	0(0)
Floxapen	12(63.2)	3(50.0)	1(33.3)	0(0)
Cotrimoxazole	2(10.5)	2(33.3)	0(0)	0(0)

Discussion

Peritonsillar abscess is a common clinical condition, and usually secondary to complicated tonsillitis with low prevalence of 0.2% in this study. This observed prevalence may be as a result of lower reported cases in the hospital. Many cases seek herbal intervention; traditional surgical treatment and self-medication.^[14] when such non-orthodox measures failed and perhaps complication sets in, such patients seek specialist care.

The age distribution of patients was peaked at third decade and lowest age group distribution was above 40 years. Peritonsillar abscess are common in adults and it is rare in children, except in children who are immunocompromised. Similar report was reported in previous study.^[15] Younger adult age group was observed in other study.^[16] There was female preponderance over male in our findings. Propably female at this age group are more prone to acquired upper respiratory infection from their children. Our study is contrary to other study with male preponderance.^[17] Other study revealed equal distribution of male and female sexes.^[18] Majority of the studied patients were urban dwellers this may be due to easy accessibility of our center in the state capital.

Majority of our patients reported more than a week after onset of their symptoms. The patients were wrongly diagnosed as cases of plasmodiasis (malaria) or enteric fever. They were poorly treated until the sore throat progresses to severe odynophagia and trismus as noted in this study. First episode of peritonsillar abscess were commoner than recurrent cases. Poorly and inadequate drainage with defective anatomy from poorly healed scar serve as loci for reinfection. Cases of both first episode and recurrent cases were reported in previous studies.^[19,20] All our patients presented with unilateral peritonsillar abscess and right side was predominantly affected. This finding is contrary to other retrospective study with predominant left peritonsillar abscess.^[21] The incidence of bilateral peritonsillar abscess was reported in other study.^[22] Aspirated pus was more than 5ml in majority of the patient which may be due to predominantly adults and late presentation. In most of these patients fine needle aspiration of the pus without incision and drainage was adequate for their treatment.

Most of the peritonsillar abscess patients were mainly referred by the first contact physician as compared to few cases that were self-reporting. These indicate the significance of family physician, paediatrician and emergency doctors in diagnosis and treatment of this disorder at early stage.

The entire patients were on analgesics with associated pain relief prior to presentation. Most of the patients also volunteer that it is only the analgesics that enable them to feed and sleep. This may be the reasons why most of our patients presented very late to ear, nose and throat outpatient clinic. Few patients presented as emergency in the casualty department to casualty officer.

Patients with peritonsillar abscess mainly presented with fever, sore throat, enlarged tonsils, deviated uvula, odynophagia, exudate on tonsils, otalgia and trismus as demonstrated by other previous studies.^[17,18,23] These symptoms ranges from those of simple infection to those of severe and complicated infection of the tonsils. Fever and sore throat occurred in acute tonsillitis while odynophagia with trismus occurred in peritonsillar abscess due to inflammation and spasm of muscles of mastication.

In this study, test aspirate was done to confirm peritonsillar abscess and to rule out other differential. Based on microbiological culture of the peritonsillar aspirate, Streptococcus species and Staphylococcus aureus were the main organisms isolated. This results is similar to findings from other studies.^[24,25] Streptococcus species and Staphylococcus aureus that were obtained are most

sensitive to the antibiotic like Cefuroxime, Gentamicin, Azithromycin, Ceftazidine, Amoxicillin and Streptomycin. There are variable resistance to Ampicillin, Cephalexin, Floxapen and Cotrimoxazole. This is supported by findings from study in Nigeria.^[26]

Majority of these patients had wrong prehospital treatment by using antimalaria and analgesics. Most of the drugs were from herbalist, over the counter and pharmacy with poor outcome. Our surgical interventions were needle aspiration to confirm the diagnosis, definitive treatment and obtain aspirate for microscopy, culture and sensitivity. Incision and drainage were performed for majority with inadequate fine needle drainage of pus while tonsillectomy was carried out for patients with recurrent peritonsillar abscess or associated recurrent tonsillitis. All our patients with peritonsillar abscess were offered medical treatment. Antibiotic inform of clavulinated amoxicillin parenteral or oral administered depending on the severity of the odynophagia. Parenteral or oral analgesic was given depending on the degree of the pain. All patients had diluted hydrogen peroxide or warm saline gargle routinely. All patients were followed up in ear, nose and throat outpatient clinic. During follow up two patients had recurrent episode and were offered tonsillectomy after treatment of acute infection.

Conclusion

Peritonsillar abscess are common disorder with female preponderance in this study. The prevalence recorded in this study was 0.2%. It usually mimic other causes of fever hence eye index of suspicion is essential. Surgical treatment remains the effective mode of management in our study.

Funding

There was no financial support. It is a self-sponsored research study.

Competing interests

All the authors declare that there were no competing interests.

Acknowledgements

The authors are most grateful to Ekiti state university teaching hospital, the staff and all the patients who participated in this study.

Reference

- Papacharalampous GX, Vlastarakos PV, Kotsis G, Davilis D, Manolopoulos L. Bilateral peritonsillar abscess: A case presentation and review of the current literature with regard to the controversies in diagnosis and treatment. Case Reports in Medicine. 2011;1-4.
- [2] Segal N, Sabri SE. Peritonsillar abscess in children in the southern district of Israel. Int Journal of Ped Otol. 2009; 73:1148-50.
- [3] Salihoglu M, Eroglu M, Yildirim AO, Cakmak A, Hardal U, Kara K. Transoral ultrasonography in the diagnosis and treatment of peritonsillar abscess. Clinical Imaging. 2013; 37:465-7.
- [4] Marom T, Cinamon U. Changing trends of peritonsillar abscess. Am J of Otol HNS. 2010; 31:162-7.

- [5] Khayr W, Taepke J. Management of peritonsillar abscess: needle aspiration versus incision and drainage versus tonsillectomy. Am J Ther. 2005; 12(4):344–350.
- [6] Steyer TE. Peritonsillar abscess: diagnosis and treatment. Am Fam Physician. 2002; 65(1):93–96.
- [7] Farmer SEJ, Khatwa MA, Zeitoun HMM. Peritonsillar abscess after tonsillectomy: a review of the literature. Ann R Coll Surg Engl. 2011; 93(5):353–357.
- [8] Naik SM, Naik SS. Interval tonsillectomy: 27 Cases of peritonsilar abscess managed in Medical College Hospital. Indian Journal of Clinical Practice. 2013; 24(4):342-6.
- [9] Kara N, Spinou C. Appropriate antibiotics for peritonsillar abscess: A 9 months cohort. Otorhinolaryngologia-Head and Neck Surgery. 2010; 40:20-4.
- [10] Wang YP, Wang MC, Lin HC, Chou P. The impact of prior tonsillitis and treatment modality on the recurrence of peritonsillar abscess: A nationwide cohort study. Recurrence of Peritonsillar Abscess in a Nationwide Cohort Study. 2014; 9:1-7.
- [11] Bartlett A, Bola S, Williams R. Acute tonsillitis and its complications: an overview. J R Nav Med Serv. 2015; 101(1):69-73.
- [12] Powell J, Wilson JA. An evidence-based review of peritonsillar abscess. Clin Otolaryngol. 2012; 37(2):136-145.
- [13] Megalamani SB, Suria G, Manickam U, Balasubramanian D, Jothimahalingam S. Changing trends bacteriology of peritonsillar abscess. J Laryngol Otol. 2008; 122(9):928–930.
- [14] Olajide GT, Olajuyin OA, Adegbiji WA. Traditional Uvulectomy: Origin, Perception, Burden and Strategies of Prevention. International Journal of Medical Reviews and Case Reports (ARTICLE IN PRESS).
- [15] Ozbek C, Aygenc E, Tuna EU, Selcuk A, Ozdem C. Use of steroids in the treatment of peritonsillar abscess. The Journal of Laryngology & Otology. 2004; 118:439-42.
- [16] Love RL, Allison R, Chambers ST. Peritonsillar infection in Christchurch 2006–2008: epidemiology and

microbiology. The New Zealand Medical Journal. 2011; 124:1336.

- [17] Iqbal SM, Husain A, Mughal S, Khan IZ, Khan IA. Peritonsillar cellulites and quinsy, clinical presentation and management. Armed Forces Med J. 2009;59(4):275– 80.
- [18] Khan MI, Khan A, Muhammad. PERITONSILLAR ABSCESS: CLINICAL PRESENTATION AND EFFICACY OF INCISION AND DRAINAGE UNDER LOCAL ANAESTHESIA. J Ayub Med Coll Abbottabad. 2011; 23(4):34-6.
- [19] Seyhun N, Batur Çalış ZA, Ekici M, Turgut S. Epidemiology and Clinical Features of Peritonsillar Abscess: Is It Associated with Seasonal Variations? Turk Arch Otorhinolaryngol 2018;10.5152/tao.2018.3362.
- [20] Powell J, Wilson JA. An evidence-based review of peritonsillar abscess. Clin Otolaryngol. 2012; 37:136-45.
- [21] Tyagi V, Kaushal A, Garg D, De S, Nagpure P. Treatment of peritonsillar abscess- A prospective study of aspiration versus incision and drainage. Calicut Med J. 2011; 9(3):e3.
- [22] Watanabe T, Suzuki M. Bilateral peritonsillar abscesses: our experience and clinical features. Ann Otol Rhinol Laryngol. 2010; 10:662–6.
- [23] Rahayu L, Putra A. E, Sari S. The Distribution of Peritonsillar Abscess Patients in Sanglah Hospital Denpasar at 2010 until 2017. Biomed Pharmacol J. 2017; 10(2).
- [24] Repanos C, Mukherjee P, Alwahab Y. Role of microbiological studies in management of peritonsillar abscess. The Journal of Laryngology & Otology. 2009; 123:877-9.
- [25] Ryan S, Papanikolaou V, Keogh I. Appraisal of the perihospital management and evolving microbiology of peritonsillar abscess disease. B-ENT. 2014; 10(1):15-20.
- [26] Okoye EL, Obiweluozor CJ, Uba BO, Odunukwe FN. Epidemiological Survey of Tonsillitis Caused By Streptococcus pyogenes among Children in Awka Metropolis (A Case Study of Hospitals in Awka Community, Anambra State). IOSR Journal of Pharmacy and Biological Sciences. 2016; 11(3):54-58.